

# 2011/12



## MEDICAL & SCIENCE MEDIA

### Cardiology & Pulmonology DVD

P.O Box 136,  
MT DRUITT N.S.W 2770 Australia

Tele: (02) 9675 7750

Fax: (02) 9675 7702

<http://www.msmedia.com.au/cardiology-dvd.php>

[Cat #: MV-1S](#)**Cardiovascular Examination DVD**

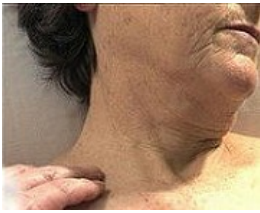

**29 minutes** - Individual, or Institutional

The film starts with a brief history, and then a demonstration of the systematic examination of the cardiovascular system in a 63-year old woman with mixed mitral valve disease. It finishes with discussion of examination technique. 2004

[Cat #: MV-2S](#)**Respiratory Examination DVD**

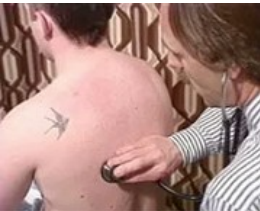

**20 minutes** - Individual, or Institutional

The systematic technique for examination of the respiratory system is demonstrated on a normal man. The programme finishes with a discussion of breath sounds, added sounds, and some constellations of physical signs, and the use of the peak flow meter. 2005

[Cat #: MV-16S](#)**Cardiac Cases 1 DVD**

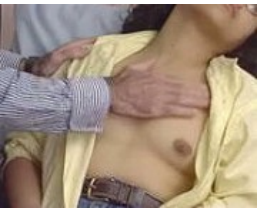

**28 minutes** - Individual, or Institutional

On this film four classical cases in adults of congenital, and valvular heart disease are presented, and their physical signs demonstrated. They are: patent ductus arteriosus; atrial septal defect; severe aortic regurgitation; and mixed aortic and mitral valve disease. Each case presentation is followed by a brief relevant discussion. This and the succeeding film together provide an excellent introduction to the diagnosis of such cardiac disorders, with the sounds well recorded. 2004

[Cat #: MV-17S](#)**Cardiac Cases 2 DVD**

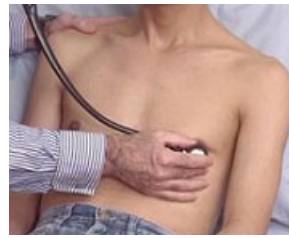

**34 minutes** - Individual, or Institutional

On this film four classical cases in adults of valvular heart disease are presented, and their physical signs demonstrated. They are: pure mitral stenosis; mitral valve prolapse; mixed mitral valve disease with aortic regurgitation; and cor pulmonale with severe tricuspid regurgitation. Each case presentation is followed by a brief relevant discussion. This and the preceding film together provide an excellent introduction to the diagnosis of such cardiac disorders, with the sounds well recorded. 2004

[Cat #: MV-19S](#)**Respiratory Physical Signs DVD**

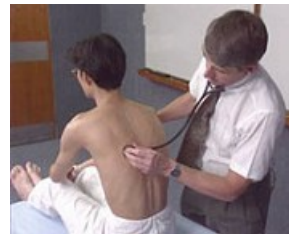

**38 minutes** - Individual, or Institutional

On this film are demonstrated five patients with different respiratory diseases, who together illustrate many of the respiratory physical signs and how to interpret them. The cases are: consolidation of the left lower lobe due to tuberculosis; acute asthma; long-standing complete atelectatic collapse of the left lung; a large right pleural effusion; and right basal bronchiectasis. The film complements Programme 2 (Examination of the Respiratory System); in this film the sounds are recorded (eg bronchial breathing, whispering pectoriloquy, and pleural friction rub). 2005



P.O Box 136,

MT DRUITT N.S.W 2770

Australia

Tele: (02) 9675 7750

Fax: (02) 9675 7702

<http://www.msmedia.com.au>